CASE REPORTS (CCBY-SA)



UDC: 616-006.81-085:615.065 DOI: https://doi.org/10.2298/VSP240726080D

Sarcoidosis-like reaction induced by immune checkpoint inhibitors in patients with advanced melanoma: a report of two cases and a brief review of the literature

Reakcija slična sarkoidozi izazvana inhibitorima kontrolnih tačaka kod bolesnika sa uznapredovalim melanomom: prikaz dva slučaja i kratak pregled literature

Branko Dujović*[†], Lidija Kandolf*[†], Tatjana Radević*[†], Nenad Petrov[‡], Željko Mijušković*[†]

Military Medical Academy, *Department of Dermatology and Venereology, [‡]Center of Pathology and Forensic Medicine, Belgrade, Serbia; [†]University of Defence, Faculty of Medicine of the Military Medical Academy, Belgrade, Serbia

Abstract

Introduction. Immunotherapy is associated with a wide range of adverse events. A drug-induced sarcoidosis-like reaction is a systemic granulomatous reaction that is no different from sarcoidosis and occurs in a certain temporal relationship with the initiation of the drug. Case report. The first presented patient was a 61-year-old male with stage IIIC BRAF-positive melanoma treated with adjuvant nivolumab therapy. After four cycles of therapy, enlarged mediastinal lymph nodes were confirmed using computed tomography. Bronchoscopy with bronchoalveolar lavage and transbronchial biopsy showed chronic granulomatous inflammation. After 12 cycles, grouped brownish-red papules and plaques covered with whitish scales were observed in the skin of both knees, and a histopathology finding indicated a sarcoidosis-like reaction. He was treated with oral prednisone, 60 mg daily in decreasing doses, and after 16 months, the enlarged mediastinal lymph nodes and skin lesions disappeared completely. The second presented patient was a 45-year-old male with stage

Apstrakt

Uvod. Imunoterapija je povezana sa širokim spektrom neželjenih događaja. Reakcija slična sarkoidozi, izazvana lekom, je sistemska granulomatozna reakcija koja se ne razlikuje od sarkoidoze i vremenski je povezana sa uzimanjem leka kojim je izazvana. **Prikaz bolesnika.** Prvi prikazani bolesnik bio je muškarac star 61 godinu sa BRAF pozitivnim melanomom u IIIC stadijumu, lečen adjuvantnom terapijom nivolumabom. Posle četiri ciklusa terapije, primenom kompjuterizovane tomografije utvrđeni su uvećani medijastinalni limfni čvorovi. Bronhoskopijom

IIIC BRAF-positive melanoma treated with adjuvant pembrolizumab therapy. After four cycles, enlarged mediastinal lymph nodes were observed. Bronchoscopy with bronchoalveolar lavage revealed granulomatous inflammation, and transbronchial biopsy confirmed sarcoidosis. Therapy with oral prednisone 40 mg daily in decreasing doses was performed in the next three months, and immunotherapy was continued. The enlarged mediastinal lymph nodes resolved after completion of adjuvant therapy. Conclusion. In most cases, a diagnosis of a sarcoidosis-like reaction requires a biopsy of the suspected lesions. It is not usually necessary to stop immunotherapy, but sometimes standard corticosteroid therapy is indicated. An interdisciplinary approach is important to distinguish true disease progression from adverse drug reaction.

Key words:

biopsy; diagnosis, differential; disease progression; drug-related side effects and adverse reactions; melanoma; sarcoidosis.

sa bronhoalveolarnom lavažom i transbronhijalnom biopsijom viđena je hronična granulomatozna inflamacija. Posle 12 ciklusa, na koži oba kolena uočene su braonkastocrvene papule i plakovi prekriveni beličastim ljuspama, a histopatološkim nalazom utvrđena je reakcija slična sarkoidozi. Lečen je prednizonom oralno, 60 mg dnevno u opadajućim dozama i posle 16 meseci je došlo do kompletnog nestanka uvećanih medijastinalnih limfnih čvorova i promena na koži. Drugi prikazani bolesnik bio je muškarac star 45 godina sa BRAF pozitivnim melanomom u IIIC stadijumu, lečen adjuvantnom terapijom pembrolizumabom. Posle četiri ciklusa, uočeno je uvećanje

medijastinalnih limfnih čvorova. Bronhoskopijom sa bronhoalveolarnom lavažom otkriveno je granulomatozno zapaljenje, a transbronhijalnom biopsijom potvrđena je sarkoidoza. Terapija prednizonom oralno 40 mg dnevno u opadajućim dozama primenjivana je naredna tri meseca, a imunoterapija je nastavljena. Uvećani medijastinalni limfni čvorovi su se povukli posle završetka adjuvantne terapije. **Zaključak.** U većini slučajeva, za postavljanje dijagnoze reakcije slične sarkoidozi potrebna je biopsija sumnjivih

lezija. Obično nije potrebno prekinuti imunoterapiju, ali je ponekad indikovana standardna terapija kortikosteroidima. Interdisciplinarni pristup je važan kako bi se razlikovala prava progresija bolesti od neželjene reakcije na lek.

Ključne reči:

biopsija; dijagnoza, diferencijalna; bolest, progresija; lekovi, neželjeni efekti i neželjene reakcije; melanom; sarkoidoza.

Introduction

Therapy with immune checkpoint inhibitors (ICIs) is associated with a wide spectrum of adverse events (AEs) related to their mechanism of action ¹. A drug-induced sarcoidosis-like reaction (DISR) is a systemic granulomatous reaction that is indistinguishable from sarcoidosis and occurs in a temporal relationship with the initiation of an offending drug ². Here, we report two cases of DSIR induced by adjuvant therapy of melanoma with ICIs.

Case report

Case 1

A 61-year-old man underwent melanoma excision from the skin of his right lower leg in October 2018. The histopathological (HP) findings were consistent with nodular melanoma: Breslow thickness 3.6 mm, Clark level IV with ulceration, and primary tumor (pT) defined as pT3b. In November 2018, a re-excision and sentinel lymph node biopsy (SLNB) was performed, and no metastasis was observed. In June 2019 and January and November 2020, excisions of satellite and in-transit metastases from the right lower leg were performed. Due to the presence of lymphadenopathy, evacuation of the right inguinal fossa was performed in December 2020, when metastasis in one lymph node had been confirmed on HP analysis. During that period, until January 2021, the patient did not receive any systemic therapy. BRAF testing from the primary tumor was performed, and a V600E mutation in the BRAF gene was detected. The patient started therapy with nivolumab in January 2021 in a standard adjuvant regime. After four cycles of therapy, follow-up thoracic computed tomography (CT) imaging showed mediastinal lymph nodes enlarged up to 28 mm in diameter (Figures 1a and 1b). From the diagnosis of primary melanoma in October 2018 until the observed enlarged mediastinal lymph nodes, the patient

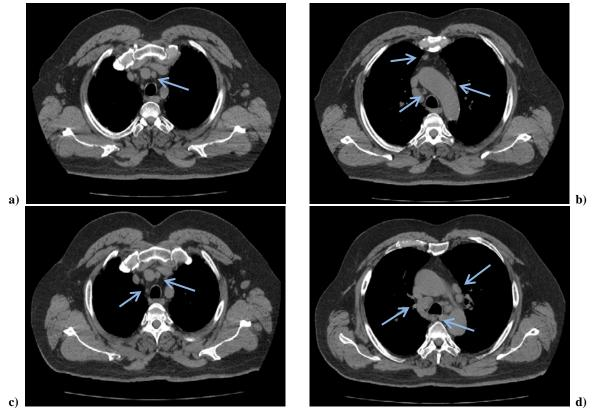

Fig. 1 – Mediastinal lymphadenopathy (blue arrows) after 4 cycles of nivolumab therapy up to 28 mm (a,b) and after 12 cycles of nivolumab therapy up to 17 mm (c, d).

underwent full body CT images every six months, which were completely normal. After 12 cycles of therapy, thoracic CT imaging showed persistence of the enlarged mediastinal lymph nodes (Figures 1c and 1d). Furthermore, grouped brownish-red papules and plaques covered with whitish scales were observed on the skin of the lower legs (Figure 2a) and dermatoscopy revealed a pattern of granulomatous inflammation - the presence of yellowishorange globular fields, permeated with linear blood vessels (Figure 2b). HP analysis of the skin sample revealed DISR of the skin (Figure 3a). Bronchoscopy with bronchoalveolar lavage (BAL) and transbronchial biopsy were taken, and HP analysis was consistent with chronic granulomatous inflammation (Figure 3b). Histochemical analyses showed no visible Periodic acid-Schiff (PAS)-sensitive fungal or acid-resistant mycobacterial infectious agents (Ziehl-Nielsen). The 24-hour urine calcium was slightly elevated, the angiotensin-converting enzyme (ACE) level was normal, and the QuantiFERON® TB test was negative. Therapy with oral prednisone 60 mg daily in decreasing doses in the next three months was started, and nivolumab therapy was discontinued after 12 cycles due to the observed progression of the disease in the form of in-transit metastases. After three months, skin lesions on the lower extremities were in regression, leaving hyperpigmented macules, and after 16 months, there was a confirmed complete remission of the enlarged mediastinal lymph nodes.

Case 2

A 45-year-old man has been diagnosed with nodular melanoma (Breslow thickness 5.2 mm, Clark level IV with ulceration) in February 2016, followed by re-excision and SLNB of the left inguinal region, without metastasis in the lymph nodes. Excision of in-transit metastases was performed in February, May, and October 2019. BRAF testing was performed, and mutation in the BRAF V600 gene was detected. From December 2019 to December 2020, adjuvant therapy with dabrafenib and trametinib was carried out. In July 2021, new in-transit metastases were excised, and in October 2021, adjuvant therapy with pembrolizumab was started. After four cycles of adjuvant therapy with pembrolizumab, follow-up thoracic CT imaging showed enlarged mediastinal lymph nodes (Figures 4a and 4b). From the diagnosis of melanoma, during the application of adjuvant target therapy until the detection of mediastinal lymphadenopathy, CT imaging of the whole body was performed every six months, with

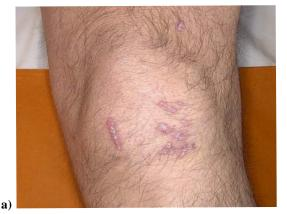

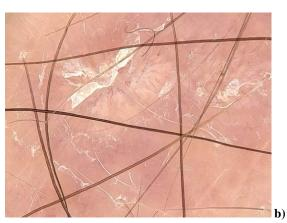

Fig. 2 – Grouped brownish-red papules and plaques covered with whitish scales in the skin of the knee, after 12 cycles of nivolumab therapy (a); Dermatoscopy of the changes on the knee reveals a pattern of granulomatous inflammation – the presence of yellowish-orange globular fields, permeated with linear blood vessels (b).

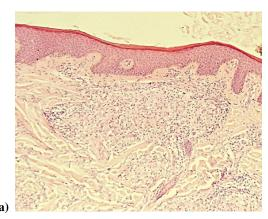

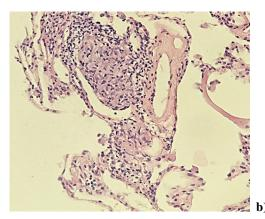

Fig. 3 – Histopathological (HP) analysis of the skin sample (a) reveals the sarcoidosis-like reaction of the skin and HP analysis of the transbronchial biopsy (b) point out to the pattern of chronic granulomatosis inflammation (hematoxylin and eosin, ×10).

completely normal findings. Bronchoscopy with BAL revealed granulomatous inflammation and transbronchial biopsy confirmed sarcoidosis on HP analysis (Figures 5a and 5b). The 24-hour urine calcium was normal, the level of ACE was slightly elevated, and the Quantiferon TB test was negative. Therapy with oral prednisone 40 mg daily in

decreasing doses in the next three months was performed, and pembrolizumab therapy was continued until the planned completion after nine cycles. After adjuvant therapy with pembrolizumab was completed, remission of enlarged mediastinal lymph nodes occurred (Figures 6a and 6b)

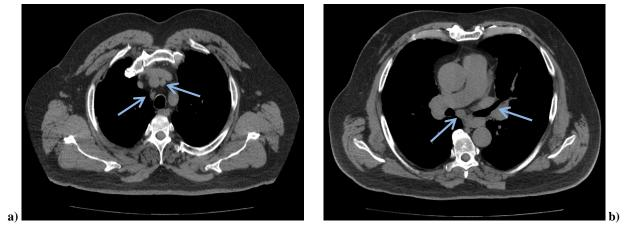

Fig. 4 – Mediastinal lymphadenopathy (blue arrows) after 4 cycles of pembrolizumab therapy up to 22 mm (a, b).

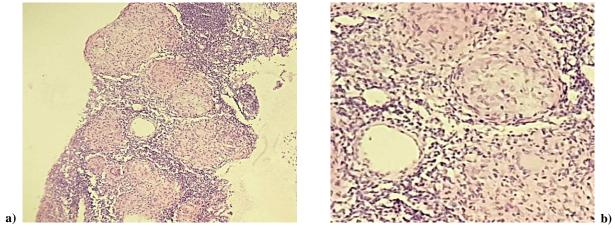

Fig. 5 – Histopathological analysis of the transbronchial biopsy point out to the pattern of chronic granulomatosis inflammation [hematoxylin and eosin, ×10 (a); ×20 (b)].

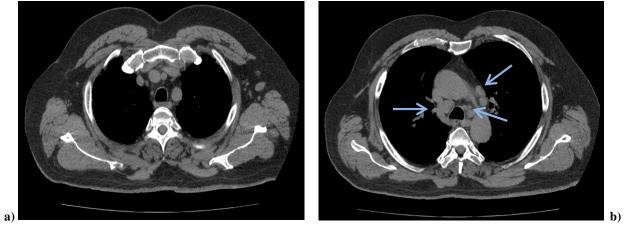

Fig. 6 – Mediastinal lymphadenopathy (blue arrows) after 9 cycles, that is the completion of adjuvant therapy with pembrolizumab up to 10 mm (a, b).

Discussion

Current treatment options for melanoma, such as immunotherapy, have significantly changed the prognosis of patients with advanced melanoma. With the increase in the number of patients receiving immunotherapy, new AEs of the therapy are discovered, and new knowledge is gained in diagnosing and treating already well-described AEs. DISR is a systemic granulomatous tissue reaction that is indistinguishable from sarcoidosis and occurs in a temporal relationship with the initiation of an offending drug, such as ICIs, tumor necrosis factor (TNF)-alpha (α) antagonists, interferons (IFNs), antiretroviral therapy, and others 2. Histopathologically, DISR granulomas most completely resemble sarcoid granulomas with the presence of non-caseous epithelioid granulomas of giant cells surrounded by lymphocytes, as well as with the occasional presence of birefringent foreign bodies, asteroid bodies, and Schaumann bodies 3-6. Anti-programmed death-1 (PD-1) antibodies promote CD4+ T-lymphocyte activation [T helper (Th) type 1 - Th1 and Th17 cells] and cytokine secretion, including IFN-α, TNF-α, IL-17, and IL-2, which may be the cause of DISR 7. In a retrospective study of patients treated with ICIs at the University of California Medical Center, DISR occurred in approximately 3.7% of patients treated with anti-cytotoxic T lymphocyte antigen-4 (anti-CTLA-4) or anti-PD-1 antibody and 6.3% of patients treated with a combination of both ¹. In the same study, the median interval from initiation of immunotherapy to the development of DISR was 5.5 months. The median interval from radiologic detection of DISR to evidence of resolution was 5.8 months ¹. In contrast, in a review of the literature by Melin et al. 8, the median time to onset of symptoms associated with granulomatosis after the introduction of immunotherapy was three months. Although it is a rare cutaneous immune-mediated AE, sarcoidosis has been shown to occur more frequently in melanoma patients treated with immunotherapy than in those treated for other cancers 9-11. Previous studies have shown that the most commonly affected organs are lymph nodes, lungs, skin, and eyes 8, 12-14. Previous research has shown that the diagnosis of DSIR is established by excluding alternative causes of granulomatous inflammation as well as idiopathic sarcoidosis, with certain specific etiologies that require special attention ². It is always necessary to rule out an underlying malignancy (disease progression) first because the neoplastic lymph node involvement detected by CT/positron emission tomography studies can mimic sarcoidosis 15. Therefore, in many cases it is important to confirm HP diagnosis in any new or growing enlargement of lymph nodes, most often hilar and mediastinal, in patients in whom we suspect DSIR. Certainly, in the case of skin changes, it is always necessary to perform a dermatoscopic examination and a biopsy of the lesion to eliminate the suspicion of cutaneous/subcutaneous metastases. As both interstitial lung disease and interstitial pneumonitis represent one of the possible side effects of immuno-oncology therapy, it is sometimes difficult to distinguish them from pulmonary sarcoidosis. What can help us in the differential diagnosis of these two AEs is that pulmonary sarcoidosis caused by immunotherapy is usually asymptomatic or with milder symptoms, while pneumonitis is usually accompanied by respiratory symptoms ¹⁶. Excluding pulmonary infections can also be challenging based on radiological imaging alone, in which case, clinical correlation and laboratory findings are crucial 17. In most cases of ICI treatment, DISR has been reported to improve after discontinuation of ICI 7. In a study by Cornejo et al. 18, 57% of patients received systemic corticosteroids, 49% had withholding or discontinuation of immunotherapy, whereas 17.9-41% of individuals used systemic corticosteroids in other trials ^{16, 19}. Looking at the data from the available literature and comparing it with idiopathic sarcoidosis, DSIR, in most cases, has milder clinical manifestations, better prognosis, and less need for systemic corticosteroids or other immunosuppressive therapy 12, 20, 21. It has not been established yet why this is so, but it is considered that it is most likely because of an earlier diagnosis of DSIR compared to idiopathic sarcoidosis due to the regular radiological controls and clinical examination of these patients. The Society for Immunotherapy of Cancer Toxicity Management Working Group has issued useful consensus guidelines for the management of ICI-related DSIR. The guidelines are as follows: in grade 1 of pulmonary sarcoidosis, consider the use of corticosteroids, continue immunotherapy, and closely monitor the patient; in grade 2, or when progressive radiographic changes with persistent and/or disturbing pulmonary symptoms occur, along with the worsening of the lung function, simultaneous involvement of critical extrapulmonary systems, or hypercalcemia associated with sarcoidosis, it is necessary to start systemic corticosteroid therapy (prednisone 1 mg/kg or IV equivalent of methylprednisolone with taper steroids over 2-4 months, depending on response) 22. The main goal in these patients is certainly to avoid discontinuation of therapy, especially in patients with a good response, but the occurrence of grade 2 or higher immune-related AEs most often leads to discontinuation of ICIs 23. The results of previous studies suggest that ICI can be safely continued in DSIR grade 1 7, 12. Results obtained from a literature review by Melin et al. 8 suggest that the occurrence of a granulomatous reaction during ICI treatment may be associated with clinical benefit. The observed response rates (75% and 69%, respectively) are higher than those typically reported with ICIs (about 43% for anti-PD-1 and 58% with the combination of ipilimumab plus nivolumab) 8. We conducted a literature review of ICI-induced sarcoidosis in patients treated for melanoma. In total, we found 88 patients described. The majority of patients are men (52%), and the most common localization is the thoracic region, skin, and lymph nodes. All other relevant data obtained from the literature review are presented in Table 1 3, 8, 9, 11, 19, 24-67. Certainly, further research and a larger number of patients are needed to prove this data.

Table 1 $Patient \ characteristics \ from \ literature \ review \ (n=88)^{\ 24-67}$

Parameter	Value
Gender	
female	42 (48)
male	46 (52)
Age (years), mean (range)	56 (22–83)
Type of ICIs	
anti-CTLA-4 monotherapy	23 (26)
anti-PD-1 monotherapy	34 (39)
anti-CTLA-4 + anti-PD-1 combined	31 (35)
Time since ICI initiation (months), median (range)	3 (1–43)
Sites and organs involved with granulomatous reaction	
thoracic	69 (78)
dermatological	36 (41)
lymph node	8 (9)
bone	5 (6)
hepatic	4 (5)
ophthalmologic	2 (2)
renal	1 (1)
Therapeutic management for DSIR	
systemic corticosteroids	34 (39)
discontinuation of immunotherapy	40 (45)
Response to treatment of DSIR $(n = 83)$	
stability	17 (20)
partial or complete regression	66 (80)

ICIs – immune checkpoint inhibitors; CTLA-4 – cytotoxic T-lymphocyte associated antigen-4; PD-1 – programmed death-1; DSIR – drug-induced sarcoidosis-like reaction.

Values are given as numbers (percentages) except for age and time since ICI initiation.

Conclusion

ICI-induced sarcoidosis has been reported in different cancers and using different ICIs. Further larger multicenter studies are needed to reveal the true incidence of DISR in melanoma patients treated with ICIs. Certainly, all previous research and case reports support the fact that the most common localizations of DISR are the lymph nodes, lungs, and skin. The differential diagnosis of DISR vs. melanoma progression requires a biopsy of the suspicious lesion in the majority of cases, but an interdisciplinary approach is always needed to distinguish the true progression of the

disease from an adverse reaction, as well as to decide to continue ICIs. In most cases, it is not necessary to discontinue ICIs. Usually, the changes resolve or regress spontaneously after discontinuation of therapy, which should be considered in the adjuvant setting. Sometimes it is necessary to start standard therapy with systemic corticosteroids, which, in most cases, have shown a good therapeutic response.

Conflict of interest

The authors declare no conflict of interest.

REFERENCES

- Smith H, Easterling R, Ma J, Moodabagil M, Meara A, Owen DH, et al. Sarcoid-like reactions to immune checkpoint inhibitors: Incidence, treatment course, and impact on cancer progression and survival. Respir Med 2024; 227: 107640.
- Chopra A, Nautiyal A, Kalkanis A, Judson MA. Drug-Induced Sarcoidosis-Like Reactions. Chest 2018; 154(3): 664–77.
- 3. Danlos FX, Pagès C, Baroudjian B, Vercellino L, Battistella M, Mimoun M, et al. Nivolumab-Induced Sarcoid-Like Granulomatous Reaction in a Patient with Advanced Melanoma. Chest 2016; 149(5): e133–6.
- Lomax AJ, McGuire HM, McNeil C, Choi CJ, Hersey P, Karikios D, et al. Immunotherapy-induced sarcoidosis in patients with melanoma treated with PD-1 checkpoint inhibitors: Case series and immunophenotypic analysis. Int J Rheum Dis 2017; 20(9): 1277–85.
- Baughman RP, Drent M, Kavuru M, Judson MA, Costabel U, du Bois R, et al. Infliximab therapy in patients with chronic sarcoidosis and pulmonary involvement. Am J Respir Crit Care Med 2006; 174(7): 795–802.
- 6. Daïen CI, Monnier A, Claudepierre P, Constantin A, Eschard JP, Houvenagel E, et al. Sarcoid-like granulomatosis in patients treated with tumor necrosis factor blockers: 10 cases. Rheumatology (Oxford) 2009; 48(8): 883–6.
- Gkiozos I, Kopitopoulou A, Kalkanis A, Vamvakaris IN, Judson MA, Syrigos KN. Sarcoidosis-Like Reactions Induced by Checkpoint Inhibitors. J Thorac Oncol 2018; 13(8): 1076–82.
- Melin A, Routier É, Roy S, Pradere P, Le Pavec J, Pierre T, et al. Sarcoid-like Granulomatosis Associated with Immune Checkpoint Inhibitors in Melanoma. Cancers (Basel) 2022; 14(12): 2937.

- 9. Reule RB, North JP. Cutaneous and pulmonary sarcoidosis-like reaction associated with ipilimumab. J Am Acad Dermatol 2013; 69(5): e272–3.
- Suozzi KC, Stahl M, Ko CJ, Chiang A, Gettinger SN, Siegel MD, et al. Immune-related sarcoidosis observed in combination ipilimumab and nivolumab therapy. JAAD Case Rep 2016; 2(3): 264–8.
- Apalla Z, Kemanetzi C, Papageorgiou C, Bobos M, Manoli M, Fotiadou C, et al. Challenges in sarcoidosis and sarcoid-like reactions associated to immune checkpoint inhibitors: A narrative review apropos of a case. Dermatol Ther 2021; 34(1): e14618.
- Chanson N, Ramos-Casals M, Pundole X, Suijkerbuijk K, José de Barros E Silva M, Lidar M, et al. Immune checkpoint inhibitorassociated sarcoidosis: A usually benign disease that does not require immunotherapy discontinuation. Eur J Cancer 2021; 158: 208–16.
- 13. Cabanié C, Ammari S, Hans S, Pobel C, Laparra A, Danlos FX, et al. Outcomes of patients with cancer and sarcoid-like granulomatosis associated with immune checkpoint inhibitors: A case-control study. Eur J Cancer 2021; 156: 46–59.
- 14. Eljilany I, Noor A, Paravathaneni M, Yassine I, Lee SJ, Othus M, et al. Granulomatous and Sarcoid-like Immune-Related Adverse Events following CTLA4 and PD1 Blockade Adjuvant Therapy of Melanoma: A Combined Analysis of ECOGACRIN E1609 and SWOG S1404 Phase III Trials and a Literature Review. Cancers (Basel) 2023; 15(9): 2561.
- Hans S, Dercle L, Champiat S, Voisin AL, Noémie C, Marabelle A, et al. Sarcoidosis-like reaction mimics progression in patients treated with immune checkpoint inhibitors. Ann Oncol 2019; 30(5): 1302P.
- Rambhia PH, Reichert B, Scott JF, Feneran AN, Kazakov JA, Honda K, et al. Immune checkpoint inhibitor-induced sarcoidosis-like granulomas. Int J Clin Oncol 2019; 24(10): 1171–81.
- Nishino M, Hatahu H, Sholl LM, Ramaiya NH. Thoracic complications of precision cancer therapies: a practical guide for radiologists in the new era of cancer care. Radiographics 2017; 37(5): 1371–87.
- 18. Cornejo CM, Haun P, English J 3rd, Rosenbach M. Immune checkpoint inhibitors and the development of granulomatous reactions. J A Acad. Dermatol 2019; 81(5): 1165–75.
- Tetzlaff MT, Nelson KC, Diab A, Staerkel GA, Nagarajan P, Torres-Cabala CA, et al. Granulomatous/sarcoid-like lesions associated with checkpoint inhibitors: A marker of therapy response in a subset of melanoma patients. J Immunother Cancer 2018; 6(1): 14.
- Costabel U, Hunningbake GW. ATS/ERS/WASOG statement on sarcoidosis. Sarcoidosis statement committee. American thoracic society. European respiratory society. World Association for Sarcoidosis and Other Granulomatous Disorders. Eur Respir J 1999; 14(4): 735–7.
- Llabres M, Brito-Zerón P, Ramos-Casals M, Sellares J. Synthetic pharmacotherapy for pulmonary sarcoidosis. Expert Opin Pharmacother 2019; 20(11): 1397–404.
- Puzanov I, Diab A, Abdallah K, Bingham CO 3rd, Brogdon C, Dadu R, et al. Managing toxicities associated with immune checkpoint inhibitors: consensus recommendations from the Society for Immunotherapy of Cancer (SITC) Toxicity Management Working Group. J Immunother Cancer 2017; 5(1): 95.
- Brahmer JR, Lacchetti C, Schneider BJ, Atkins MB, Brassil KJ, Caterino JM, et al. Management of immune-related adverse events in patients treated with immune checkpoint inhibitor therapy: American society of clinical oncology clinical practice guideline. J Clin Oncol 2018; 36(17): 1714–68.
- 24. Eckert A, Schoeffler A, Dalle S, Phan A, Kiakonama L, Thomas L. Anti-CTLA4 monoclonal antibody induced sarcoidosis in a

- metastatic melanoma patient. Dermatology 2009; 218(1): 69-70
- Berthod G, Lazor R, Letovanec I, Romano E, Noirez L, Mazza Stalder J, et al. Pulmonary sarcoid-like granulomatosis induced by ipilimumab. J Clin Oncol 2012; 30(17): e156–9.
- Vogel WV, Guislain A, Kvistborg P, Schumacher TN, Haanen JB, Blank CU. Ipilimumab-induced sarcoidosis in a patient with metastatic melanoma undergoing complete remission. J Clin Oncol 2012; 30(2): e7–10.
- 27. Wilgenhof S, Morlion V, Seghers AC, Du Four S, Vanderlinden E, Hanon S, et al. Sarcoidosis in a patient with metastatic melanoma sequentially treated with anti-CTLA-4 monoclonal antibody and selective BRAF inhibitor. Anticancer Res 2012; 32(4): 1355–9.
- 28. Andersen R, Nørgaard P, Al-Jailawi MK, Svane IM. Late development of splenic sarcoidosis-like lesions in a patient with metastatic melanoma and long-lasting clinical response to ipilimumab. Oncoimmunology 2014; 3(8): e954506.
- Murphy KP, Kennedy MP, Barry JE, O'Regan KN, Power DG. New-onset mediastinal and central nervous system sarcoidosis in a patient with metastatic melanoma undergoing CTLA4 monoclonal antibody treatment. Oncol Res Treat 2014; 37(6): 351–3.
- Martínez Leboráns L, Esteve Martínez A, Victoria Martínez AM, Alegre de Miquel V, Berrocal Jaime A. Cutaneous sarcoidosis in a melanoma patient under ipilimumab therapy. Dermatol Ther 2016; 29(5): 306–8.
- Koelzer VH, Rothschild SI, Zihler D, Wicki A, Willi B, Willi N, et al. Systemic inflammation in a melanoma patient treated with immune checkpoint inhibitors - an autopsy study. J Immunother Cancer 2016; 4: 13.
- 32. Reuss JE, Kunk PR, Stonman AM, Gru AA, Slingluff CL Jr, Gaughan EM. Sarcoidosis in the setting of combination ipilimumab and nivolumab immunotherapy: a case report & review of the literature. J Immunother Cancer 2016; 4: 94.
- Montaudié H, Pradelli J, Passeron T, Lacour JP, Leroy S. Pulmonary sarcoid-like granulomatosis induced by nivolumab. Br J Dermatol 2017; 176(4): 1060–3.
- Reddy SB, Possick J, Kluger HM, Galan A, Han D. Sarcoidosis Following Anti-PD-1 and Anti-CTLA-4 Therapy for Metastatic Melanoma. J Immunother 2017; 40(8): 307–11.
- 35. *Dunn-Pirio AM, Shah S, Eckstein C.* Neurosarcoidosis following Immune Checkpoint Inhibition. Case Rep Oncol 2018; 11(2): 521–6.
- Nishino M, Sholl LM, Awad MM, Hatabu H, Armand P, Hodi FS. Sarcoid-Like Granulomatosis of the Lung Related to Immune-Checkpoint Inhibitors: Distinct Clinical and Imaging Features of a Unique Immune-Related Adverse Event. Cancer Immunol Res 2018; 6(6): 630–5.
- 37. Faviez G, Bonsquet E, Rabeau A, Rouquette I, Collot S, Goumarre C, et al. Sarcoid-like granulomatosis in cancer patients treated with immune checkpoints inhibitors. Rev Mal Respir 2018; 35(9): 963–7. (French)
- Laroche A, Alarcon Chinchilla E, Bourgeault E, Doré MA. Erythema Nodosum as the Initial Presentation of Nivolumab-Induced Sarcoidosis-Like Reaction. J Cutan Med Surg 2018; 22(6): 627–9.
- 39. Yatim N, Mateus C, Charles P. Sarcoidosis post-anti-PD-1 therapy, mimicking relapse of metastatic melanoma in a patient undergoing complete remission. Rev Med Interne 2018; 39(2): 130–3.
- Jespersen H, Bjursten S, Ny L, Levin M. Checkpoint inhibitorinduced sarcoid reaction mimicking bone metastases. Lancet Oncol 2018; 19(6): e327.
- 41. Dimitriou F, Frauchiger AL, Urosevic-Maiwald M, Naegeli MC, Goldinger SM, Barysch M, et al. Sarcoid-like reactions in patients receiving modern melanoma treatment. Melanoma Res 2018; 28(3): 230–6.

- 42. Lu Y. FDG PET/CT Course of Pembrolizumab Associated Multiorgan Sarcoidosis. Clin Nucl Med 2019; 44(2): 167–8.
- 43. Fukuchi K, Hikawa M, Sano Y, Kasuya A, Aoshima M, Tatsuno K, et al. Sarcoid-like reaction and vitiligo occurring after nivolumab therapy in a patient with metastatic melanoma. J Dermatol 2019; 46(10): e359–60.
- 44. Cervantes J, Rosen A, Debesa L, Dickinson G, Alonso-Llamazares J. Granulomatous Reaction in a Patient with Metastatic Melanoma Treated with Ipilimumab: First Case Reported with Isolated Cutaneous Findings. Actas Dermo-Sifiliográficas 2019; 110(1): 43–9.
- 45. Toumeh A, Sakhi R, Shah S, Arudra SK, De Las Casas LE, Skeel RT. Ipilimumab-Induced Granulomatous Disease Occurring Simultaneously With Disease Progression in a Patient With Metastatic Melanoma. Am J Ther 2016; 23(4): e1068–71.
- Lidar M, Giat E, Garelick D, Horovitz Y, Amital H, Steinberg-Silman Y, et al. Rheumatic manifestations among cancer patients treated with immune checkpoint inhibitors. Autoimmun Rev 2018; 17(3): 284–9.
- Burillo-Martinez S, Morales-Raya C, Prieto-Barrios M, Rodriguez-Peralto JL, Ortiz-Romero PL. Pembrolizumab-Induced Extensive Panniculitis and Nevus Regression: Two Novel Cutaneous Manifestations of the Post-immunotherapy Granulomatous Reactions Spectrum. JAMA Dermatol 2017; 153(7): 721–2.
- 48. Nandavaram S, Nadkarni A. Ipilimumab-Induced Sarcoidosis and Thyroiditis. Am J Ther 2018; 25(3): e379–80.
- Tan I, Malinzak M, Salama AKS. Delayed onset of neurosarcoidosis after concurrent ipilimumab/nivolumab therapy. J Immunother Cancer 2018; 6(1): 77.
- Van Willigen WW, Gerritsen WR, Aarntzen EHJG. 18F-FDG PET/CT of Multiorgan Sarcoid-Like Reaction During Anti-PD-1 Treatment for Melanoma. Clin Nucl Med 2019; 44(11): 905–6.
- Wang LL, Patel G, Chiesa-Fuxench ZC, McGettigan S, Schuchter L, Mitchell TC, et al. Timing of Onset of Adverse Cutaneous Reactions Associated With Programmed Cell Death Protein 1 Inhibitor Therapy. JAMA Dermatol 2018; 154(9): 1057–61.
- Woodbeck R, Metelitsa AI, Naert KA. Granulomatous Tumoral Melanosis Associated with Pembrolizumab Therapy: A Mimicker of Disease Progression in Metastatic Melanoma. Am J Dermatopathol 2018; 40(7): 523–6.
- Tissot C, Carsin A, Freymond N, Pacheco Y, Devonassoux G. Sarcoidosis complicating anti-cytotoxic T-lymphocyteassociated antigen-4 monoclonal antibody biotherapy. Eur Respir J 2013; 41(1): 246–7.
- Firwana B, Ravilla R, Raval M, Hutchins L, Mahmoud F. Sarcoidosis-like syndrome and lymphadenopathy due to checkpoint inhibitors. J Oncol Pharm Pract 2017; 23(8): 620– 4.
- 55. Rodriguez EF, Lipson E, Suresh K, Cappelli LC, Monaco SE, Maleki Z. Immune checkpoint blocker-related sarcoid-like granulomatous inflammation: a rare adverse event detected in lymph node aspiration cytology of patients treated for advanced malignant melanoma. Hum Pathol 2019; 91: 69–76.
- 56. Chorti E, Kanaki T, Zimmer L, Hadaschik E, Ugurel S, Gratsias E, et al. Drug-induced sarcoidosis-like reaction in adjuvant

- immunotherapy: Increased rate and mimicker of metastasis. Eur J Cancer 2020; 131: 18–26.
- Frohlich M, Wang H, Sakr L. Sarcoid-like Reaction Discovered on EBUS-TBNA of Intrathoracic Lymph Nodes During Immunotherapy for Metastatic Melanoma. J Immunother 2020; 43(2): 75–8.
- Tulbah RI, Rowe SP, Solnes LB, Jaradi MS. Nivolumab-Associated Pulmonary and Bone Sarcoidosis in a Patient With Melanoma of Unknown Primary. Clin Nucl Med 2019; 44(9): e519–21.
- Urrego-Callejas T, Sandoval-Álvarez S, Gómez-Wolff R, Vásquez G. Cutaneous and Pulmonary Sarcoid-Like Reaction Induced by Nivolumab: Case Report and Brief Literature Review. J Clin Rheumatol 2021; 27(8S): S460–4.
- 60. Marcoval J, Bauer-Alonso A, Fornons-Servent R, Jiménez-Colomo L, Sabaté-Llobera A, Penín RM. Subcutaneous sarcoidosis induced by pembrolizumab in a melanoma patient mimicking subcutaneous metastasis at ¹⁸F-FDG PET/CT. Rev Esp Med Nucl Imagen Mol (Engl Ed) 2021; 40(4): 255–6.
- 61. Keukeleire S, Schwarze J, Awada G, Everaert H, Van Binst AM, Cras L, et al. An atypical sarcoid-like reaction during anti-protein death 1 treatment in a patient with metastatic melanoma. Melanoma Res 2020; 30(5): 524–7.
- 62. Garanzini EM, Scaramuzza D, Spadarella G, Di Guardo L, Marchianò A. Sarcoidosis-like disease mimicking metastases during adjuvant ipilimumab therapy in advanced melanoma patient: CT scan and MRI help in managing difficult clinical decision. BJR Case Rep 2020; 6(2): 20190065.
- 63. Mobini N, Dhillon R, Dickey J, Spoon J, Sadrolashrafi K. Exclusive Cutaneous and Subcutaneous Sarcoidal Granulomatous Inflammation due to Immune Checkpoint Inhibitors: Report of Two Cases with Unusual Manifestations and Review of the Literature. Case Rep Dermatol Med 2019; 2019: 6702870.
- 64. Chahin M, Stack A, Siddiqi A, Shaikh M. Is it metastatic melanoma or is it sarcoidosis? Non-caseating granulomas due to pembrolizumab. BMJ Case Rep 2020; 13(12): e240701.
- 65. Pham JP, Star P, Wong S, Damian DL, Saw RPM, Whitfeld MJ, et al. Cutaneous sarcoidosis due to immune-checkpoint inhibition and exacerbated by a novel BRAF dimerization inhibitor. Skin Health Dis 2021; 1(4): e71.
- 66. O'Connor C, Finnegan P, Power DG, Bennett M, Bourke JF. Pembrolizumab-associated erythema nodosum in the treatment of metastatic melanoma. Immunotherapy 2022; 14(13): 1021–6.
- 67. Cao Y, Afzal MZ, Gutmann EJ, Shirai K. Rare immune-related adverse events in a patient with metastatic melanoma: a case report highlighting sarcoidosis-like reactions triggered by immune-checkpoint inhibitors. Melanoma Res 2024; 34(1): 70–5.

Received on July 26, 2024 Revised on August 30, 2024 Revised on October 7, 2024 Accepted on October 18, 2024 Online First November 2024